A. Khalil; MP Debray

H, 57 ans

Clinique: Toux

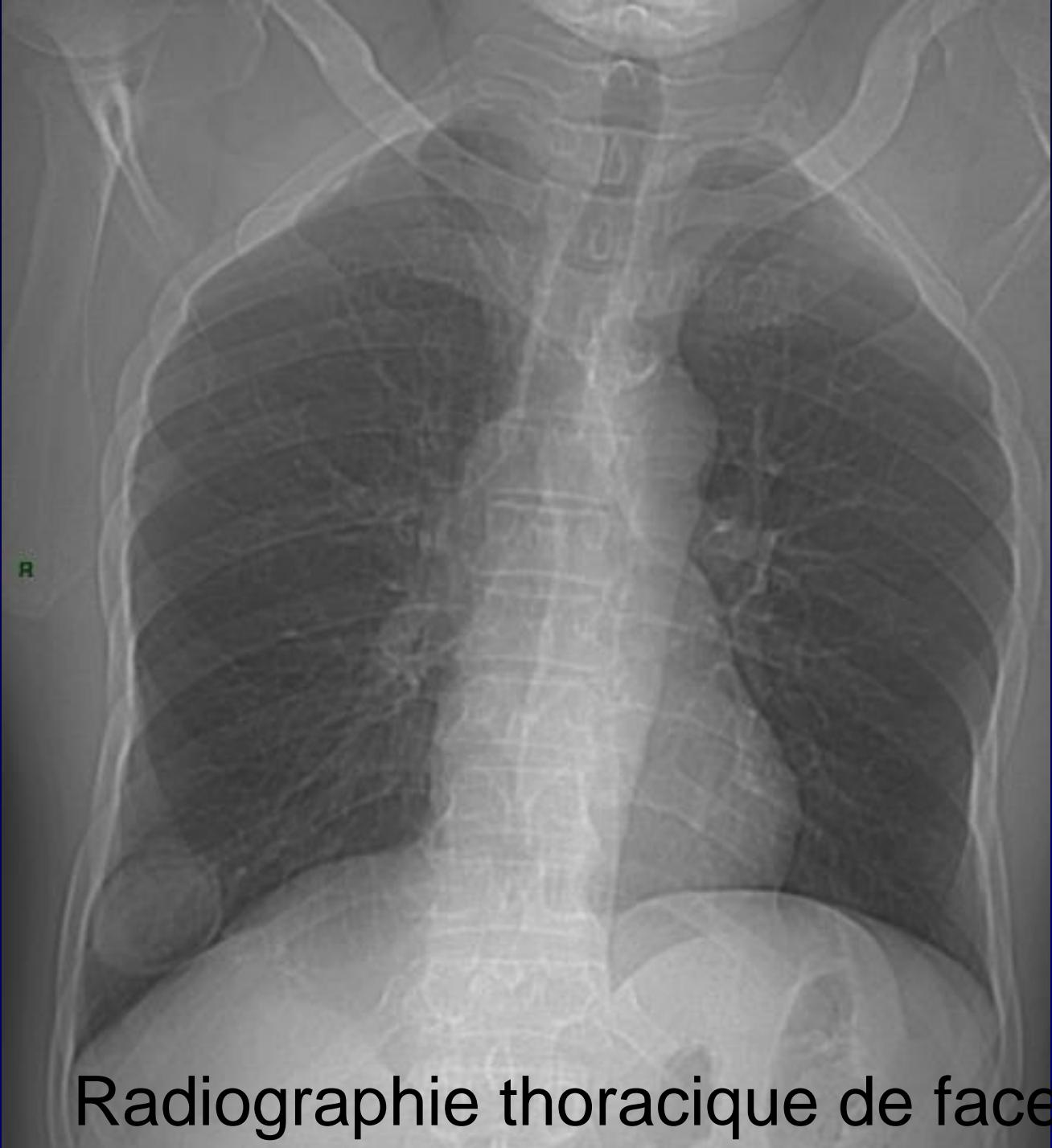

Radiographie thoracique de face



Diagnostic ?



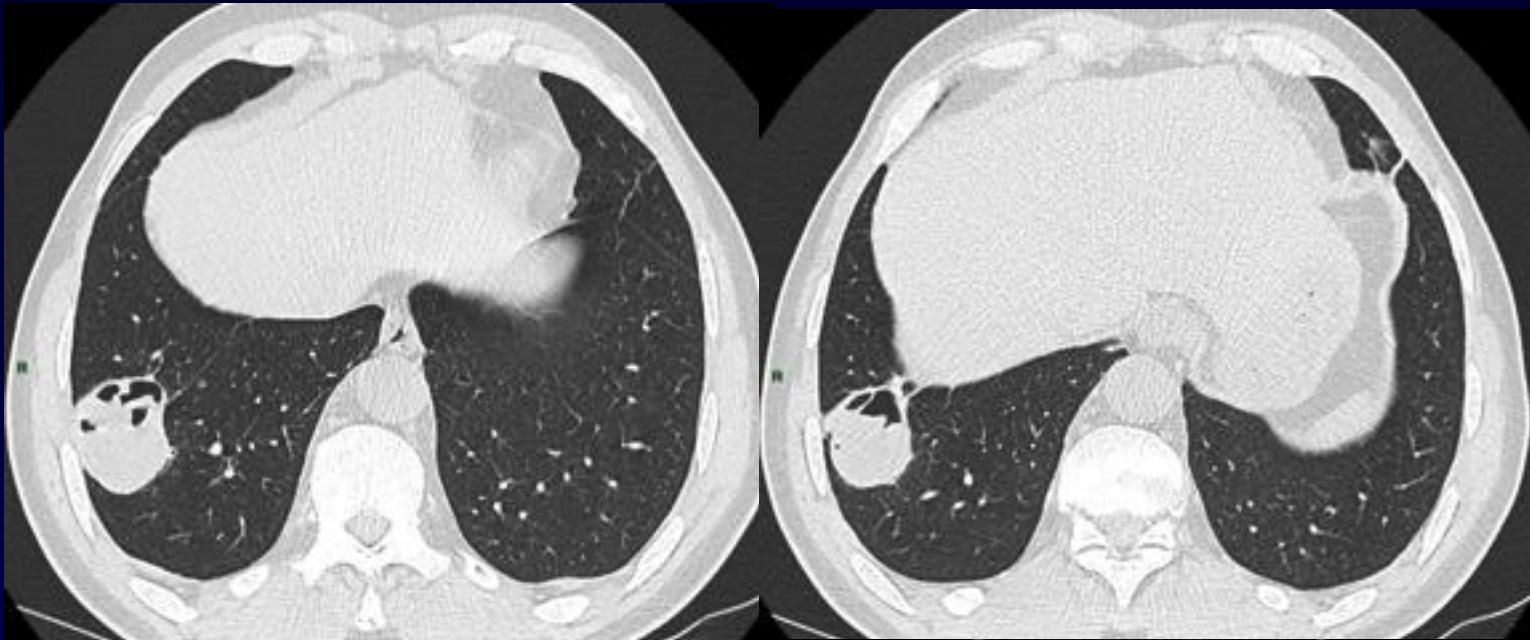

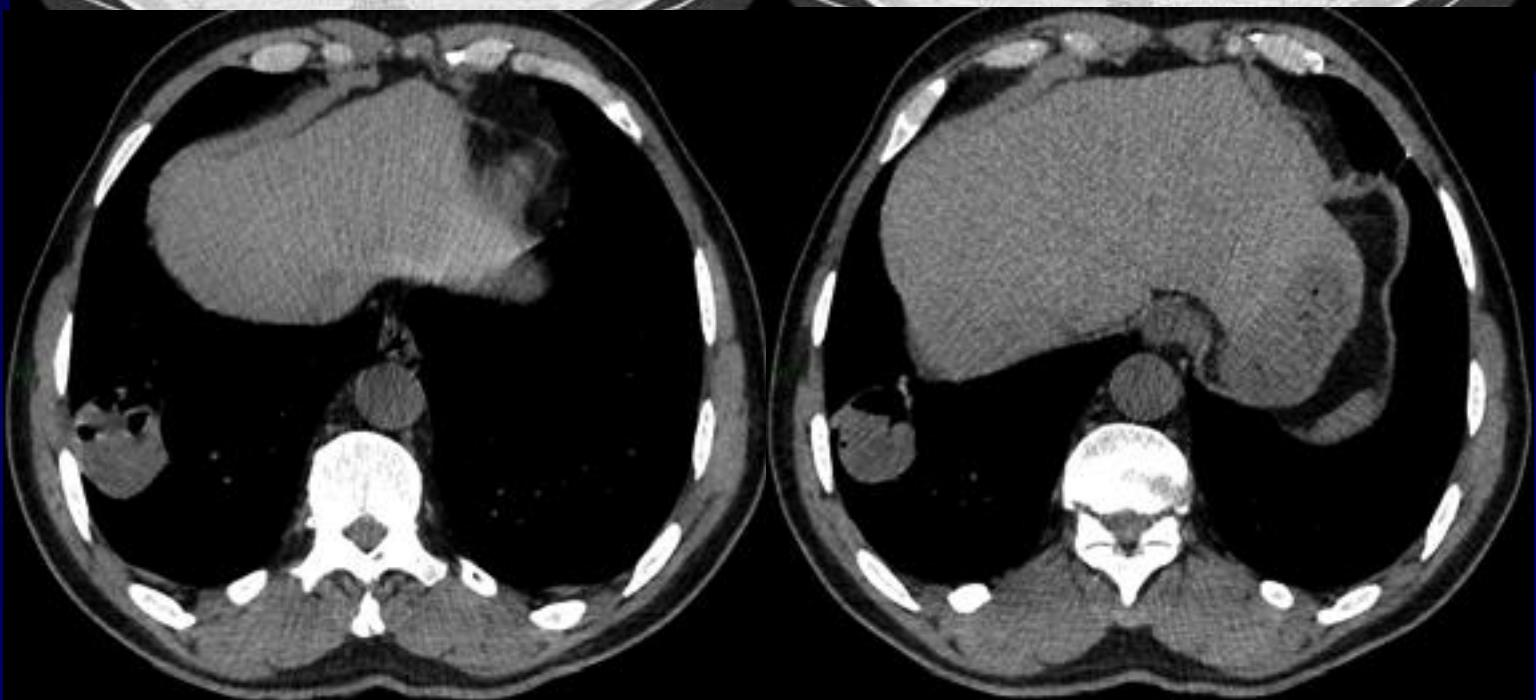

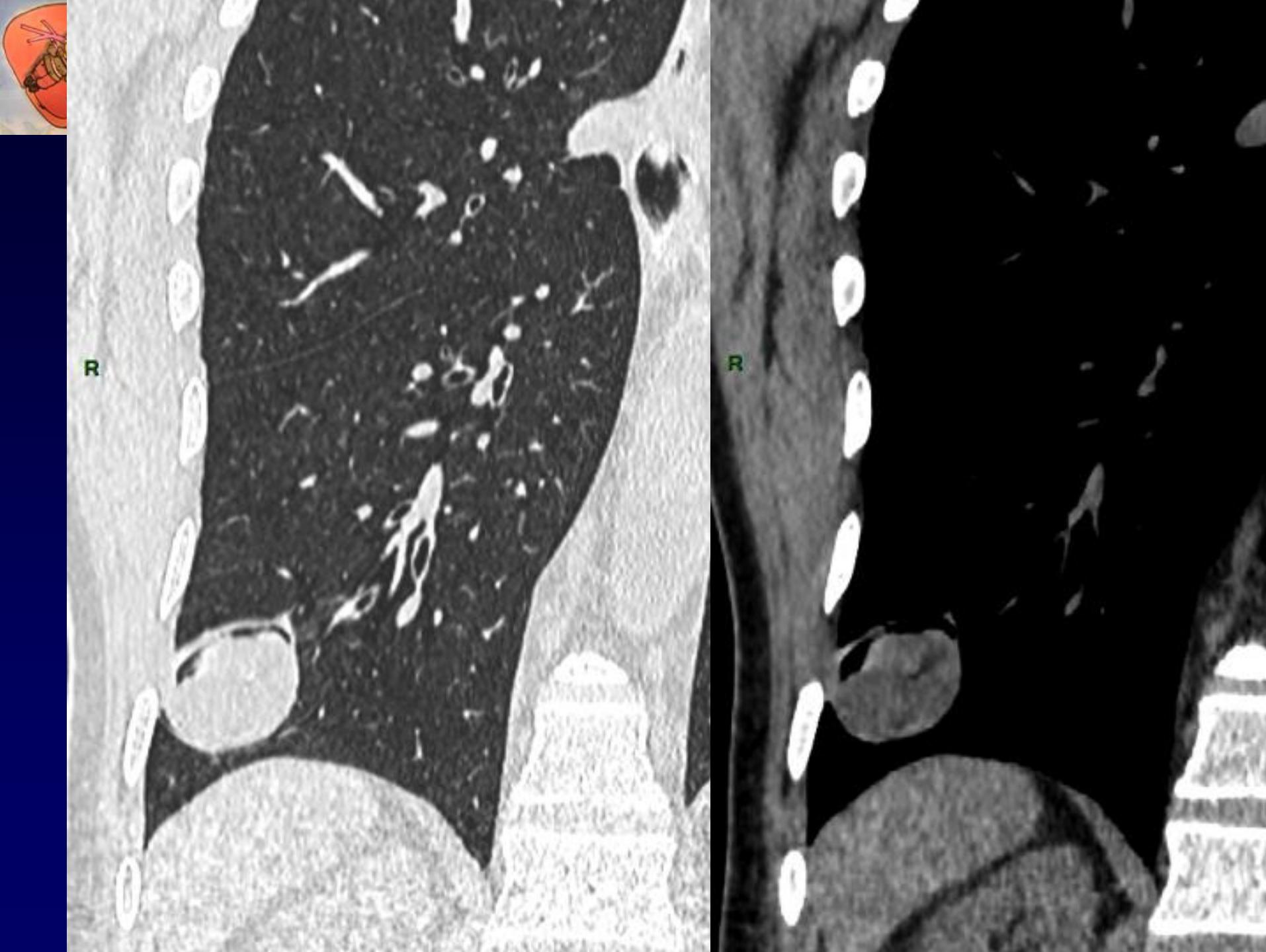

R

R















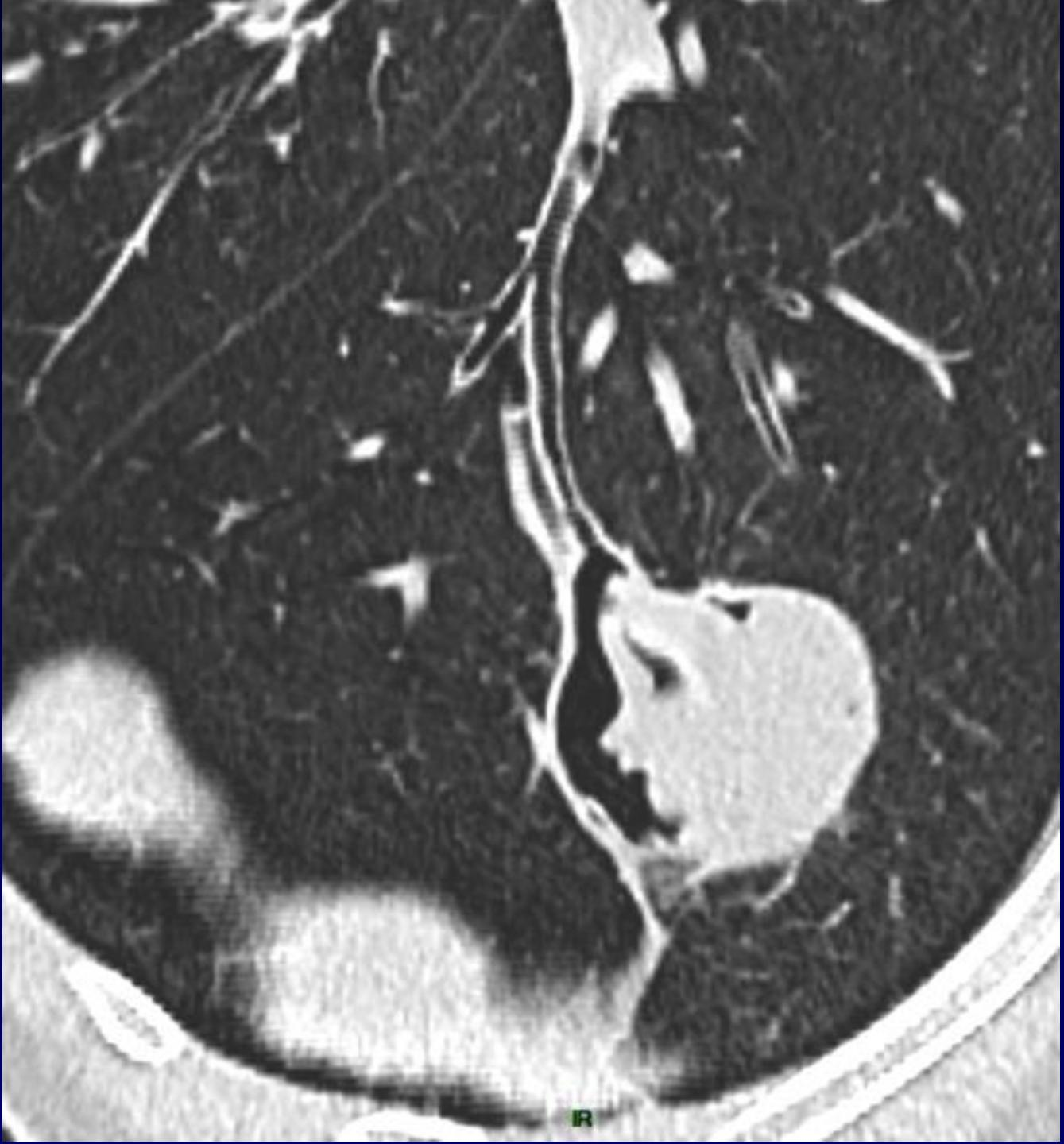

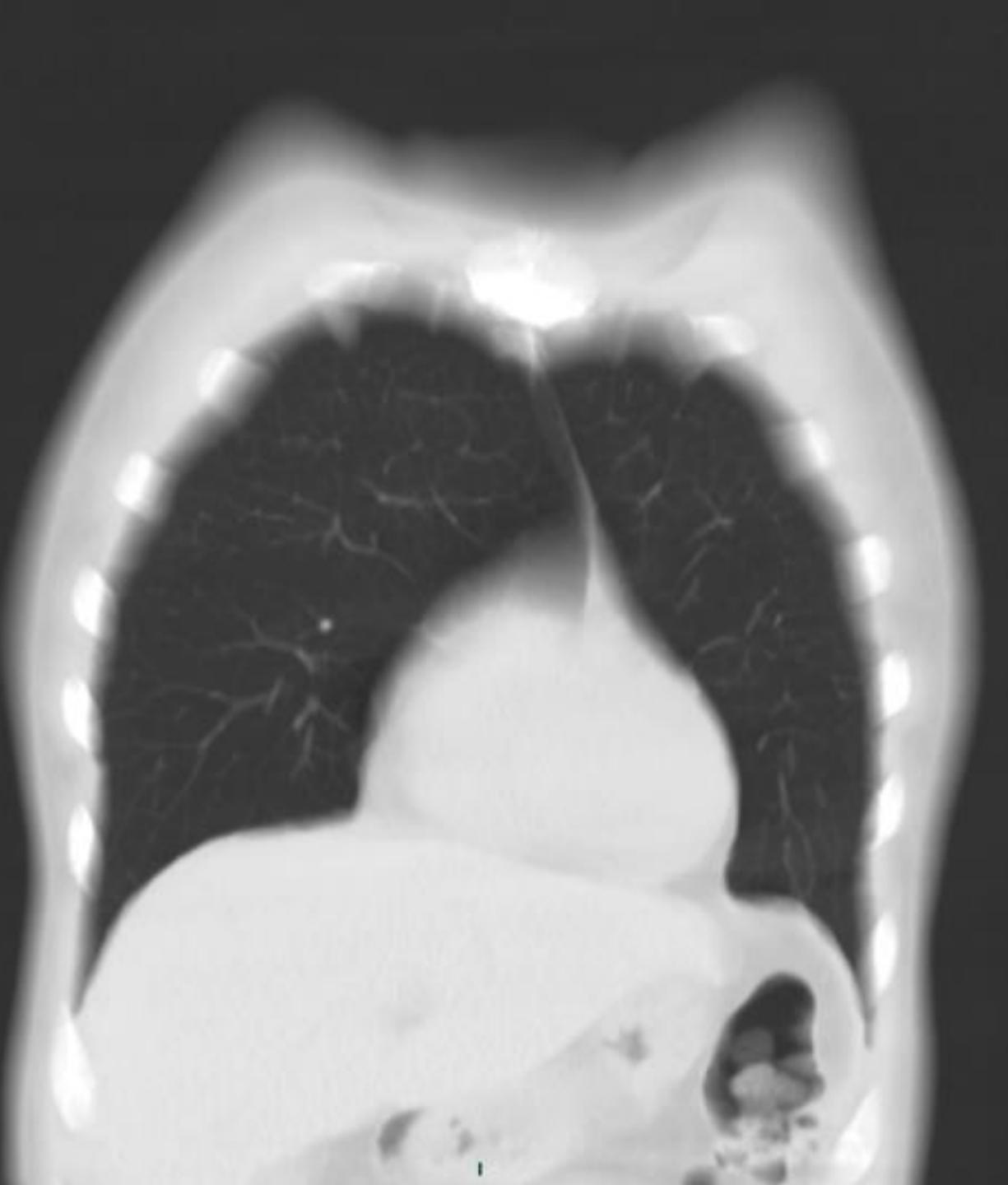

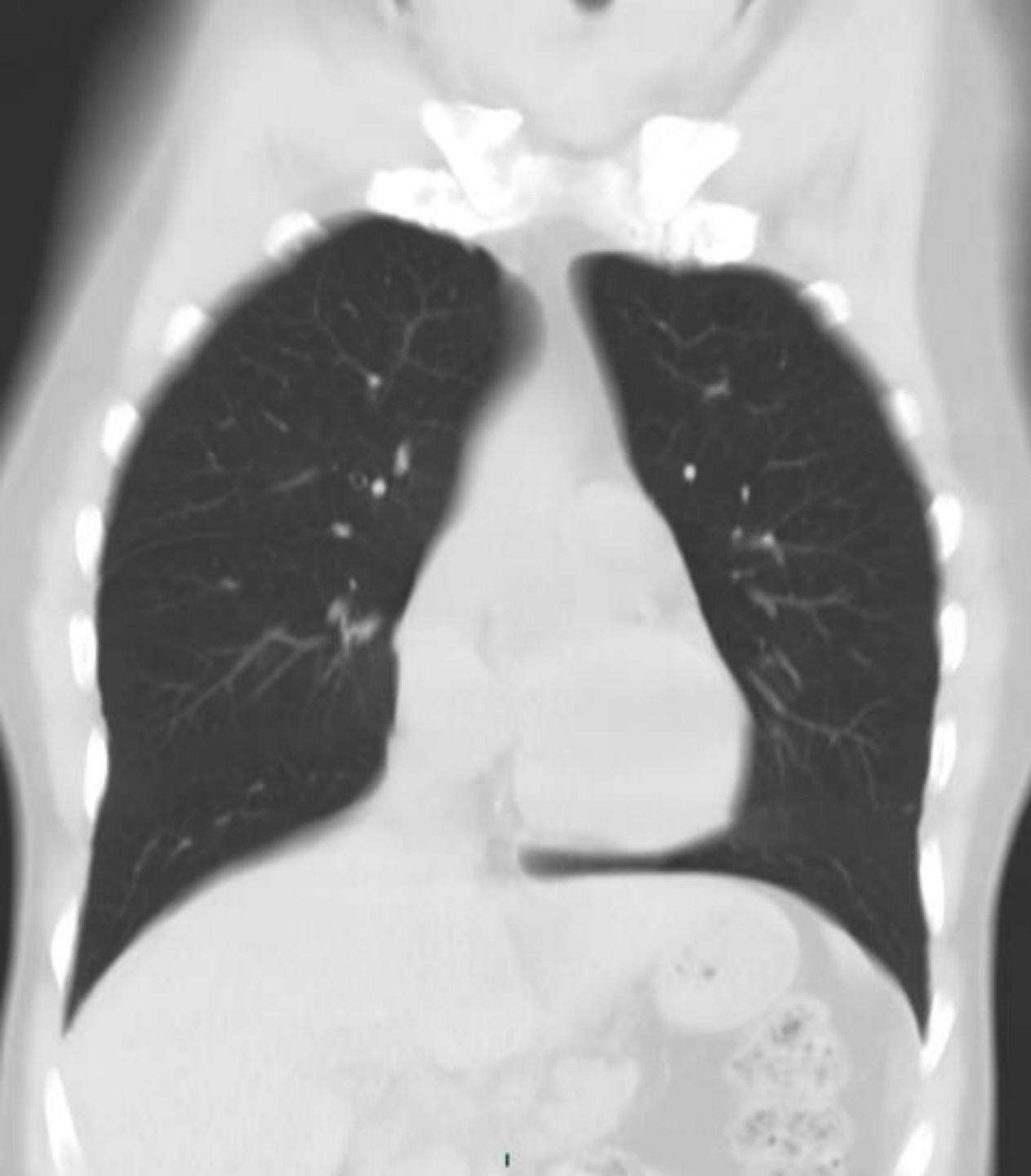

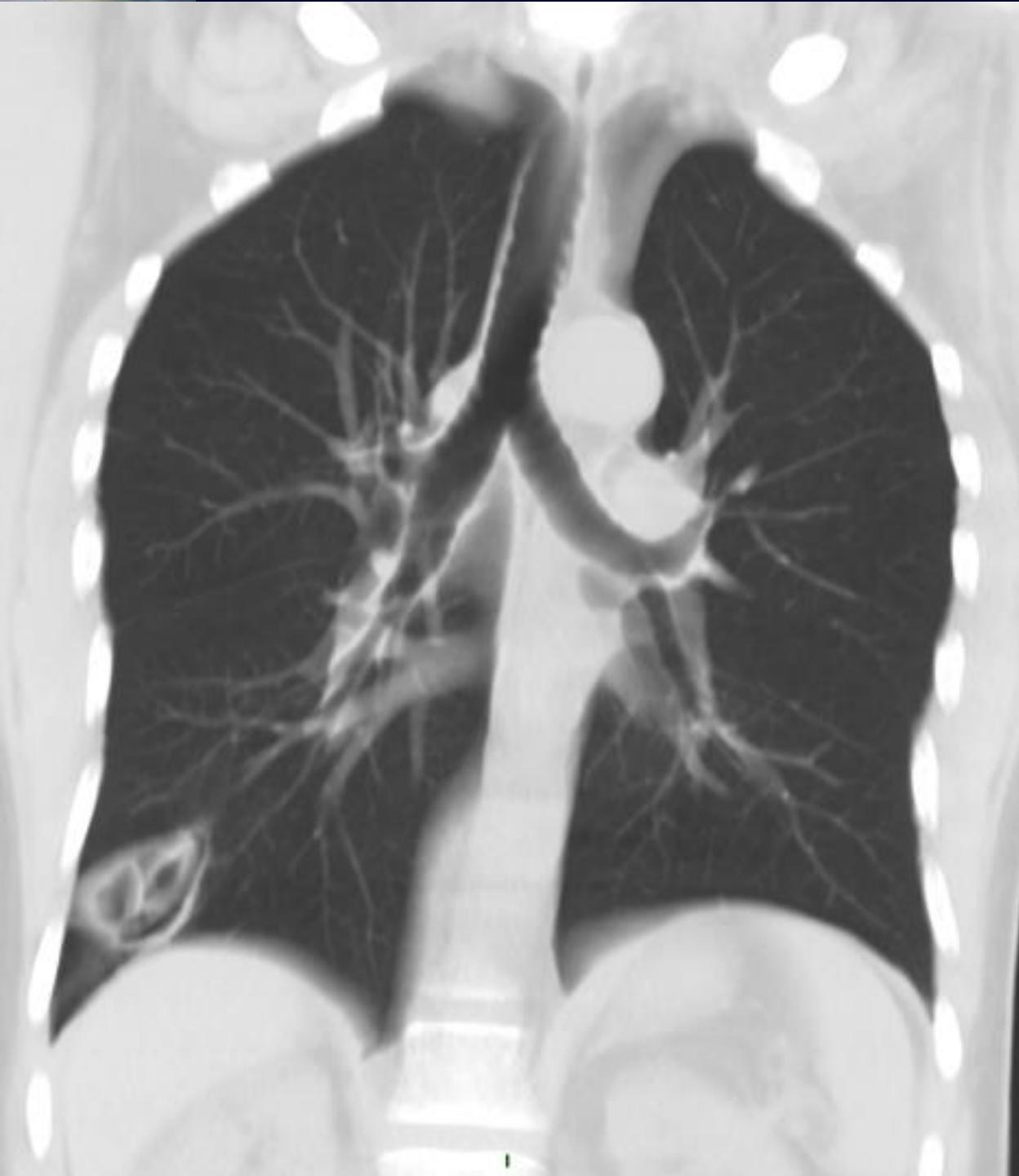

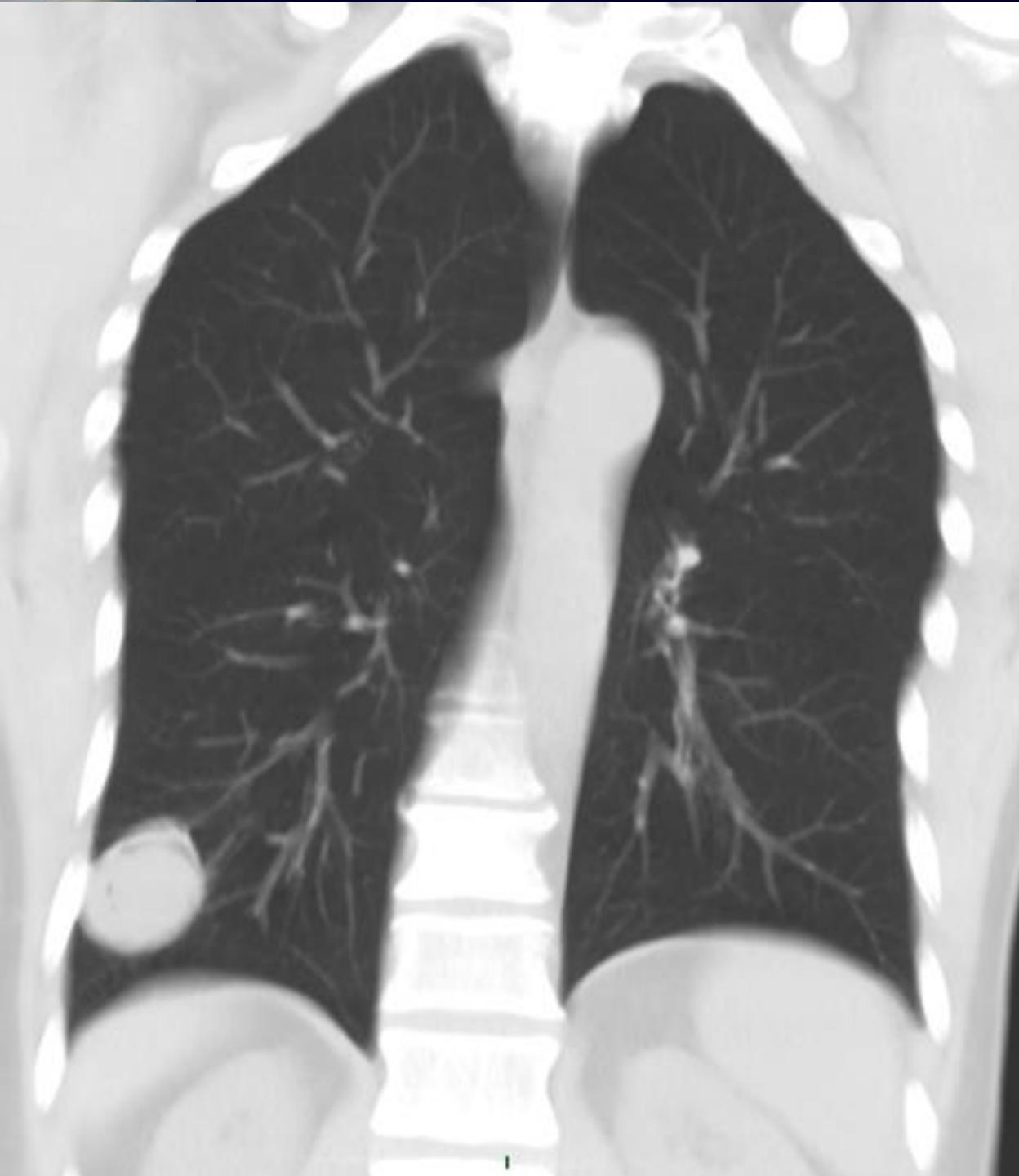

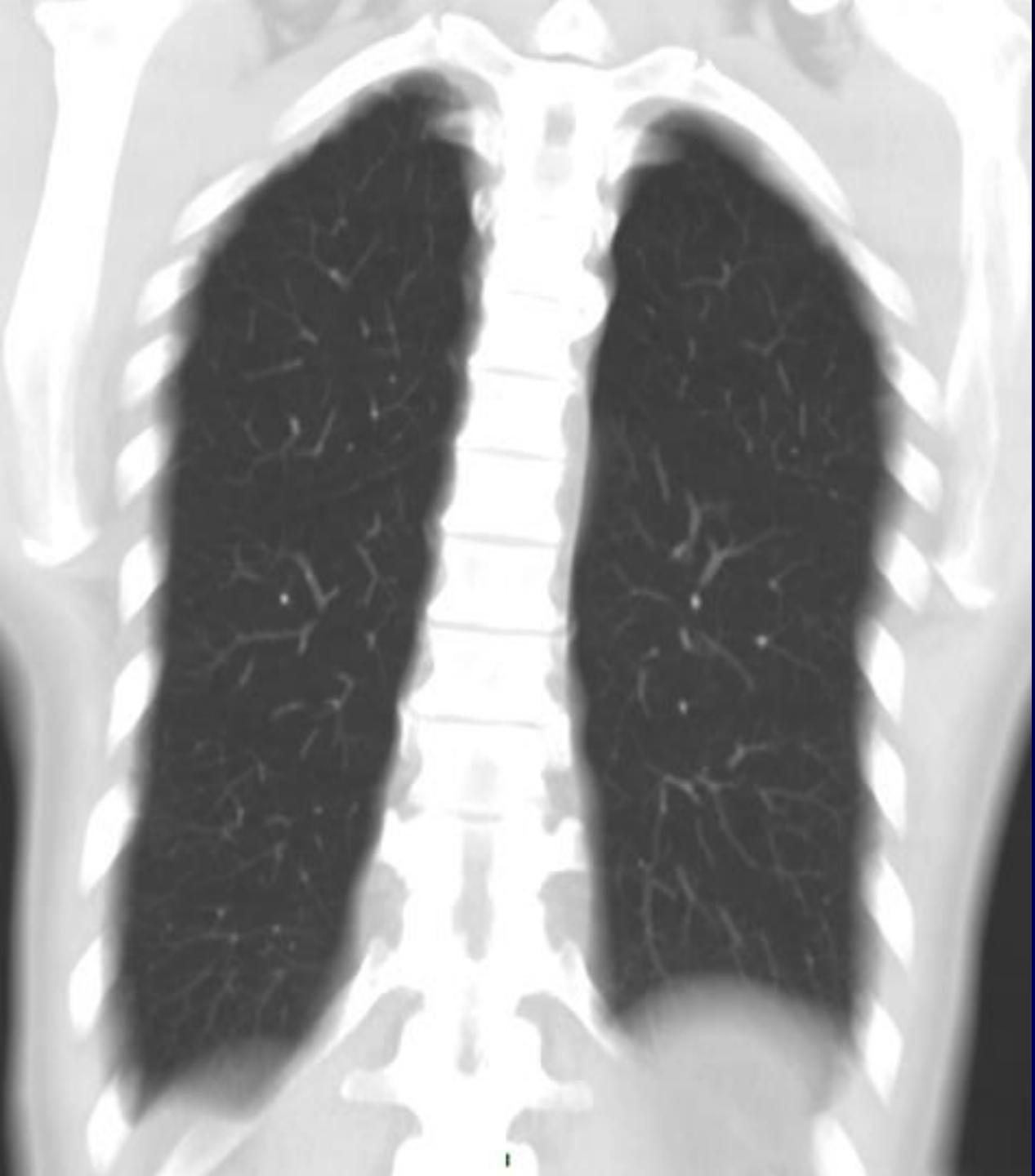

Diagnostic

Kyste hydatique rompu

Sérologie positive , chir +